**Table 4.1 : Summing up of the Branches of External Carotid Artery**



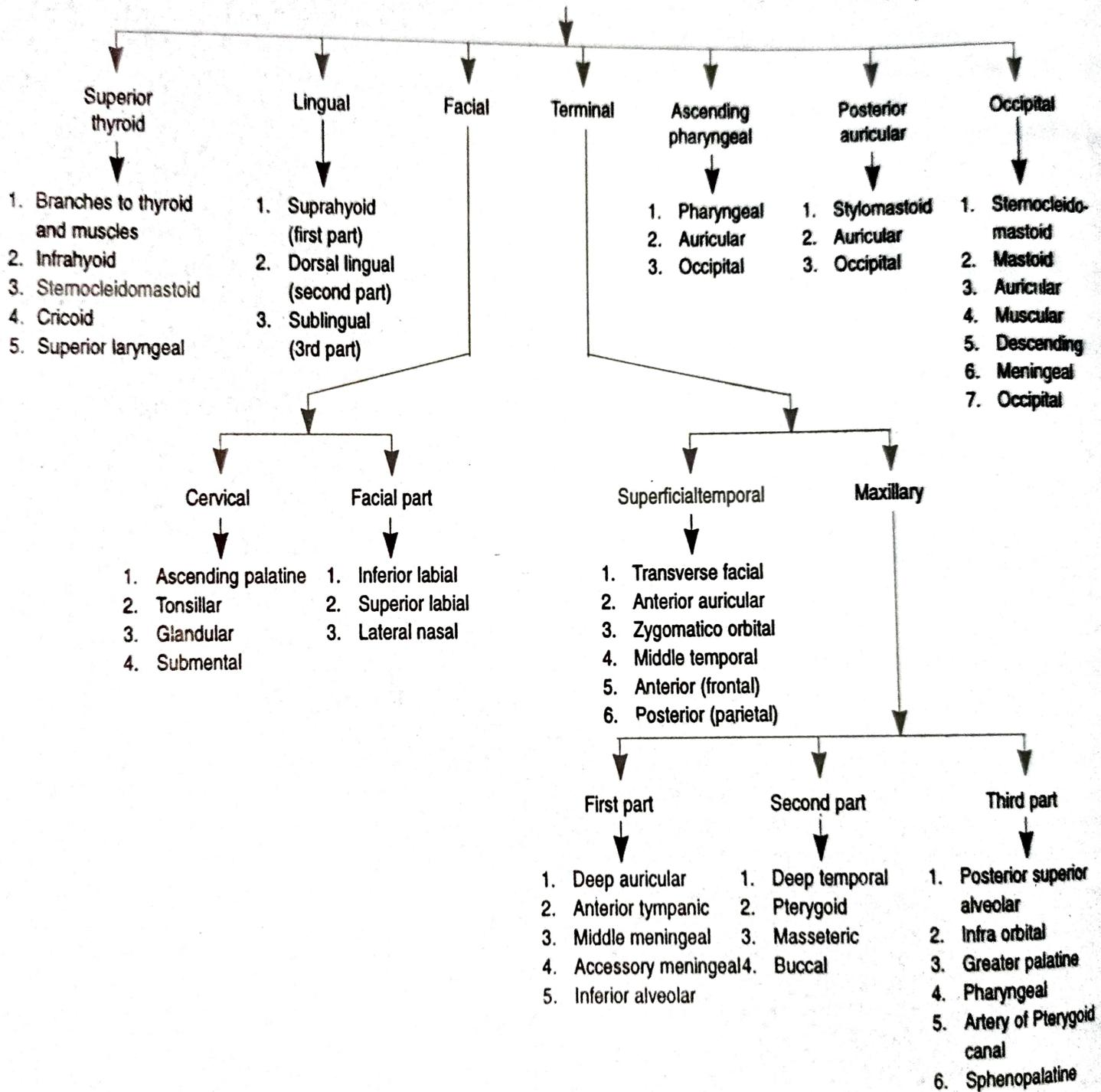

### Branches of Internal Carotid



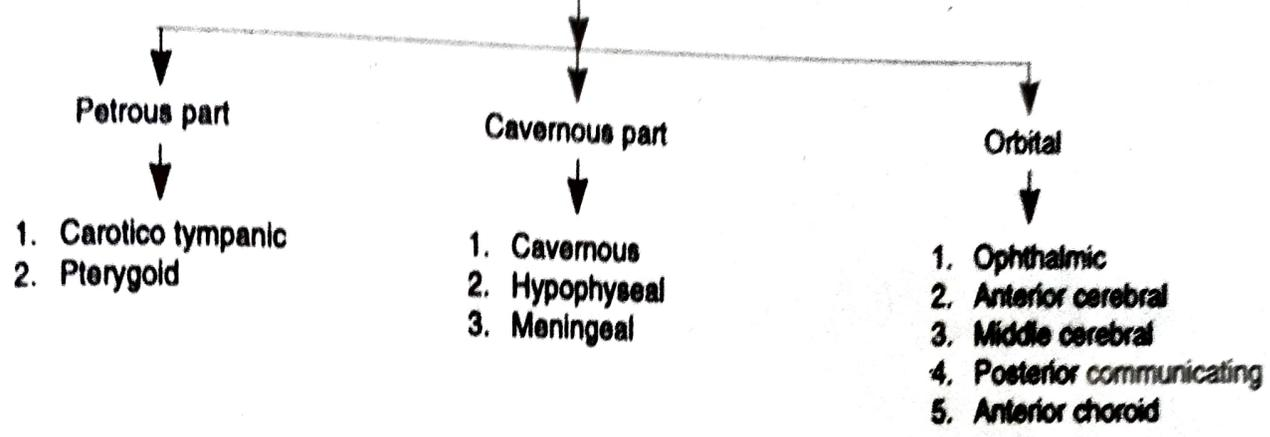

### Branches of Middle Meningeal

- 1. Ganglionic
- 2. Petrosal
- 3. Superior tympanic
- 4. Temporal
- 5. Anastomotic
- 6. Anterior (Frontal)
- 7. Posterior (Parietal)

### Branches of Ophthalmic artery

- 1. Central artery of retina
- 2. Lacrimal
- 3. Muscular
- 4. Three groups of Ciliary
  - (a) Long posterior
  - (b) Short posterior
  - (c) Anterior
- 5. Supra orbital
- 6. Posterior ethmoidal
- 7. Anterior ethmoidal
- 8. Meningeal
- 9. Medial palpebral
- 10. Supratrochlear
- 11. Dorsal nasal

### Branches of Subclavian Artery



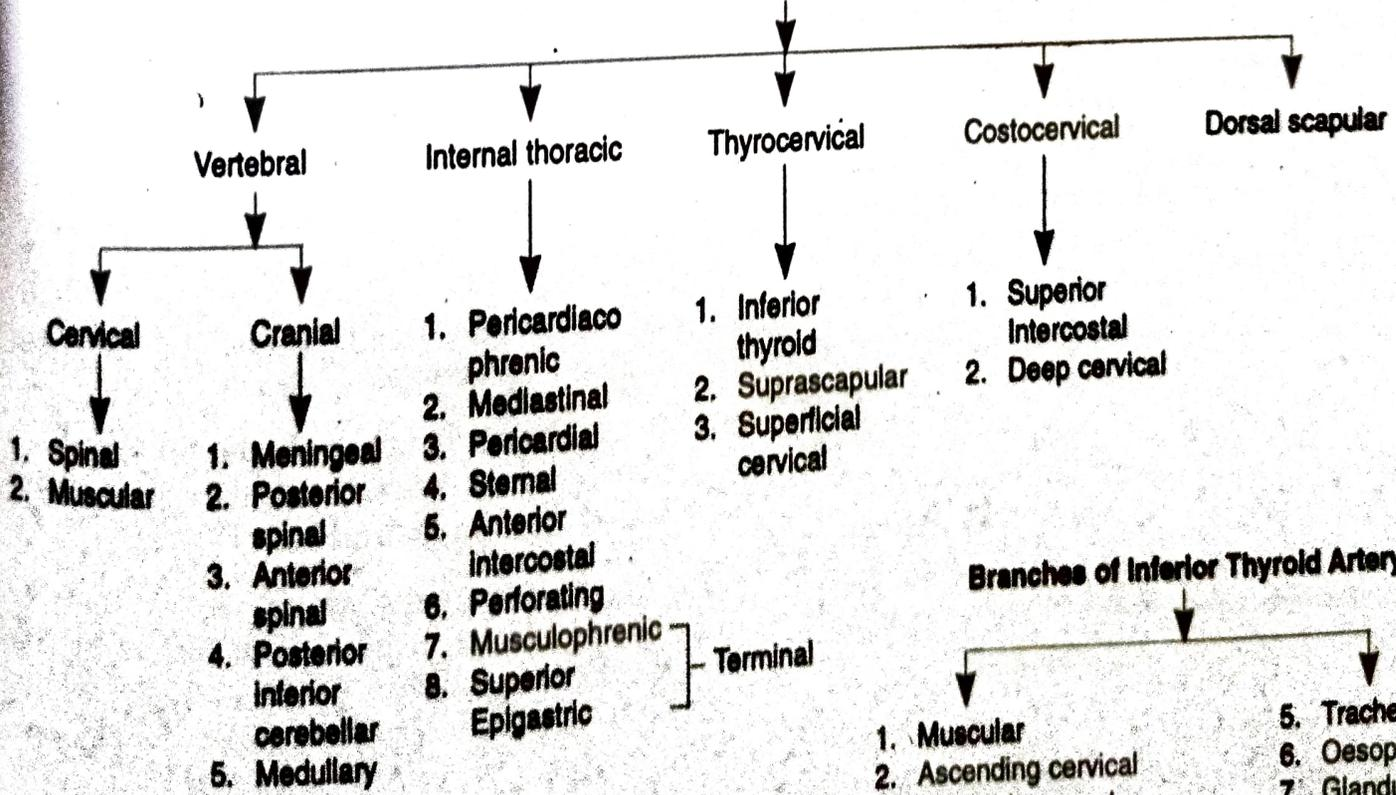

### Branches of Inferior Thyroid Artery

- 1. Muscular
- 2. Ascending cervical
- 3. Inferior laryngeal
- 4. Pharyngeal
- 5. Tracheal
- 6. Oesophageal
- 7. Glandular