Fig. I-1 Planes of Section of a Round Object.



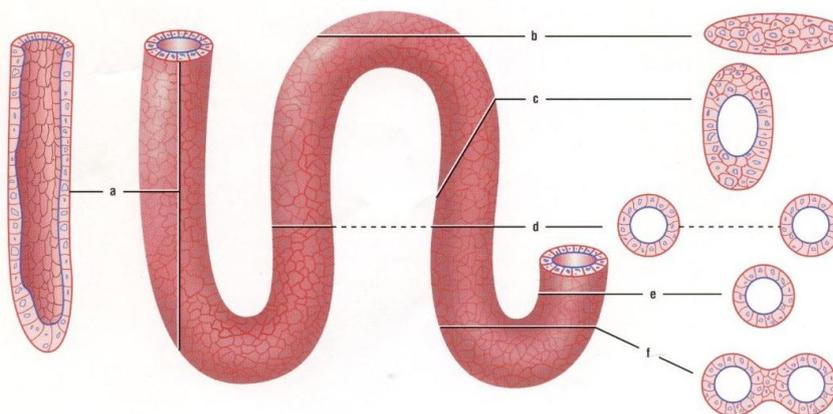

I. INTERPRETATION OF HISTOLOGIC SECTIONS



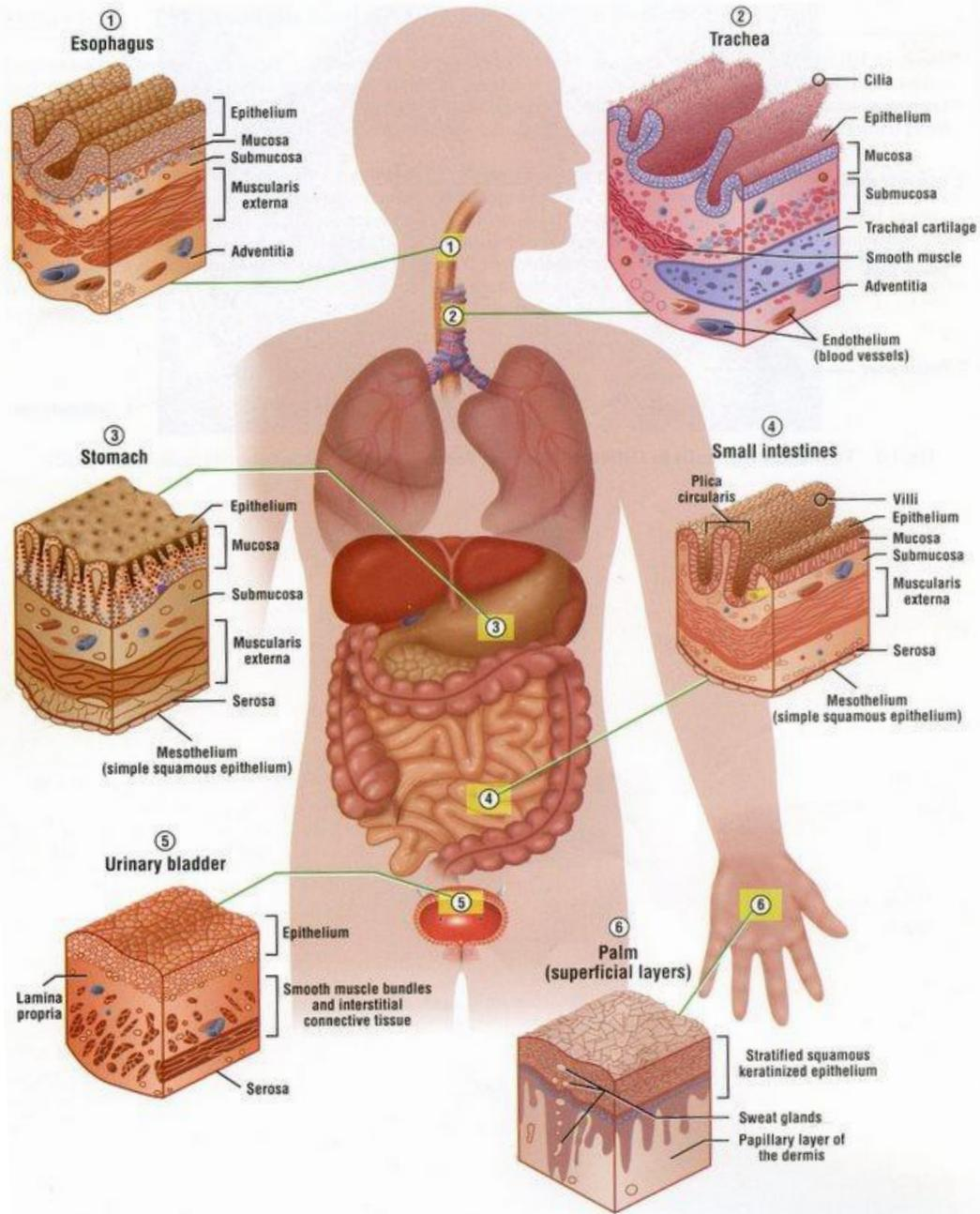

II. EPITHELIAL TISSUE



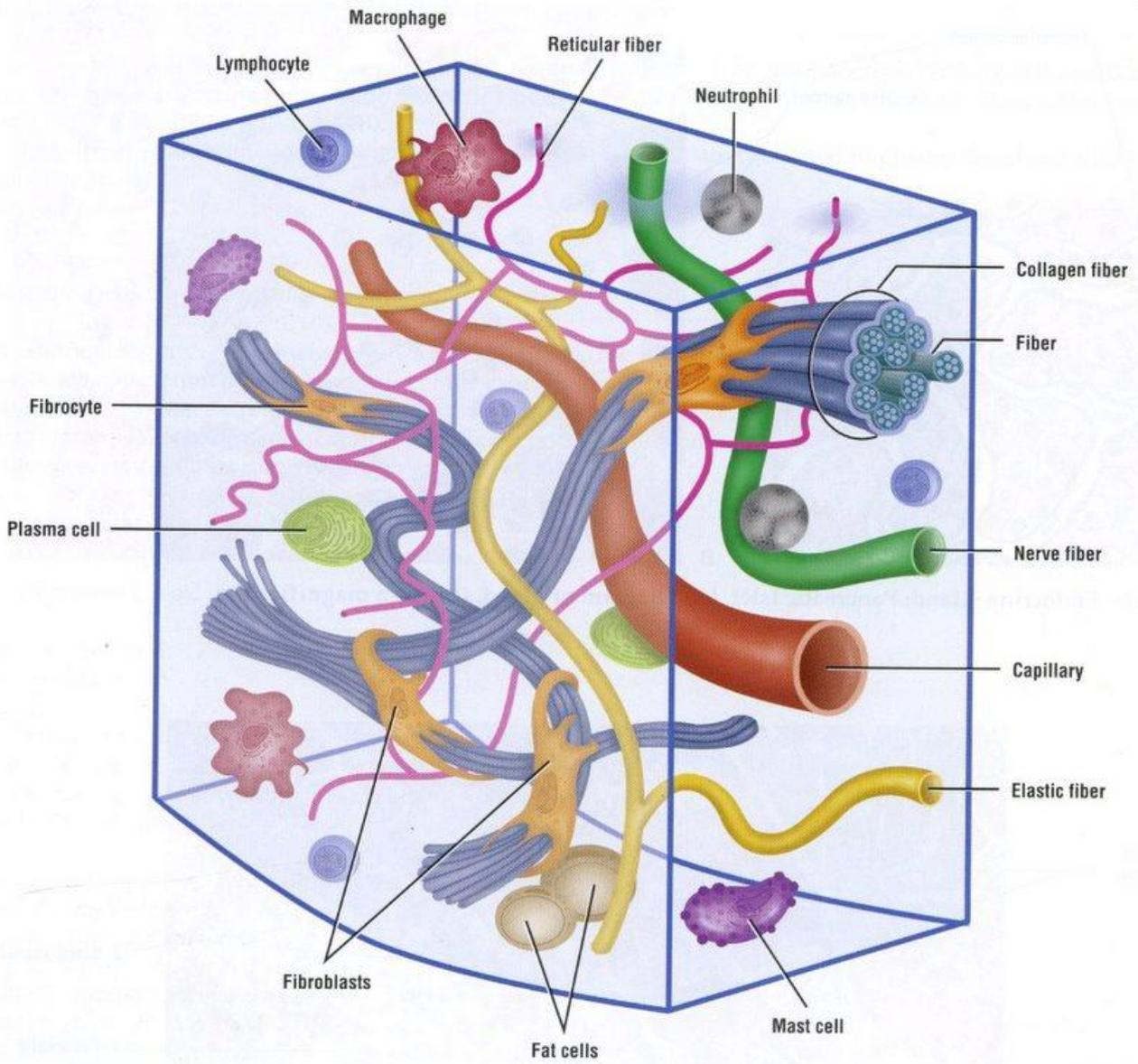

III. CONNECTIVE TISSUE



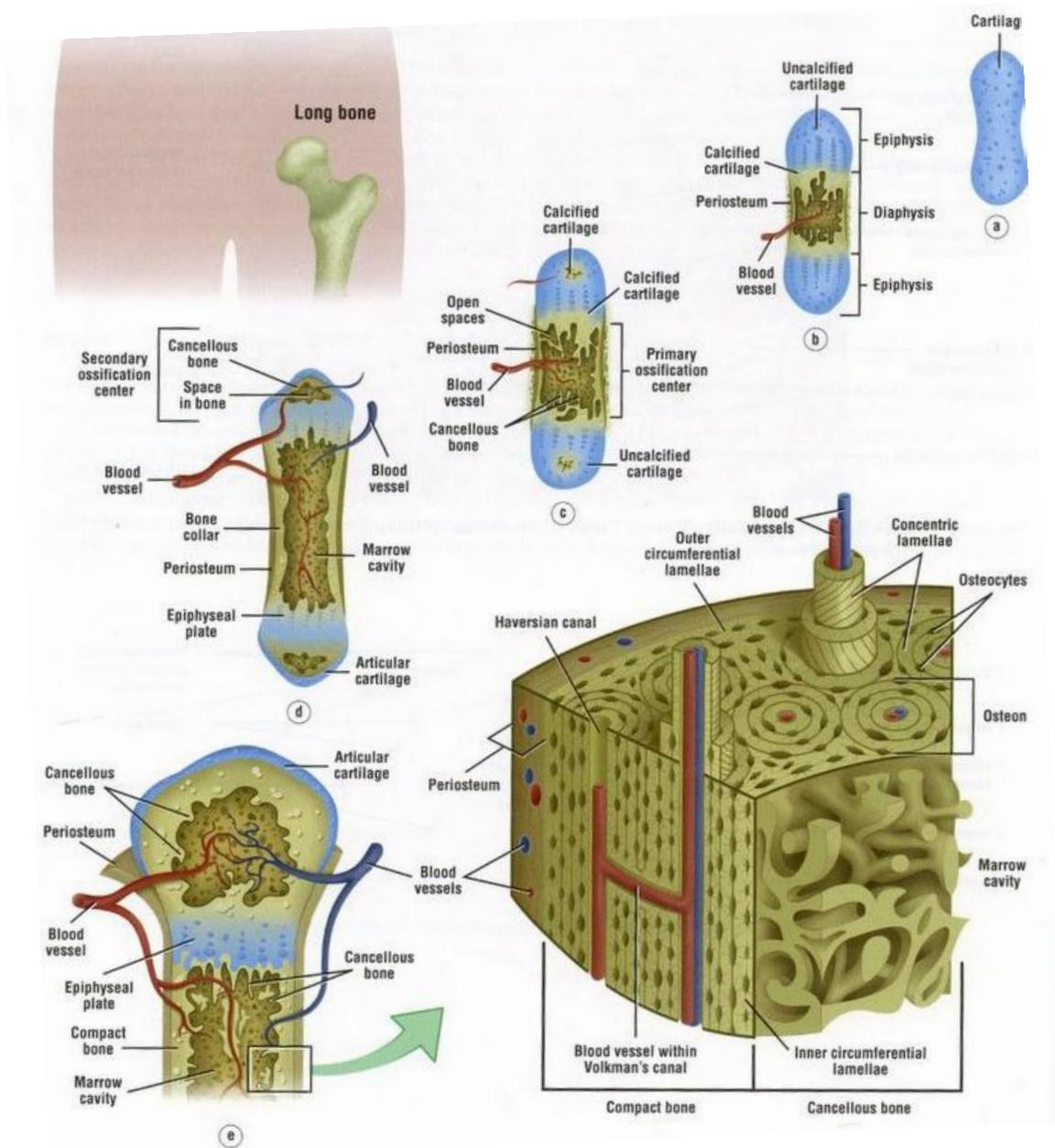

IV. CARTILAGE



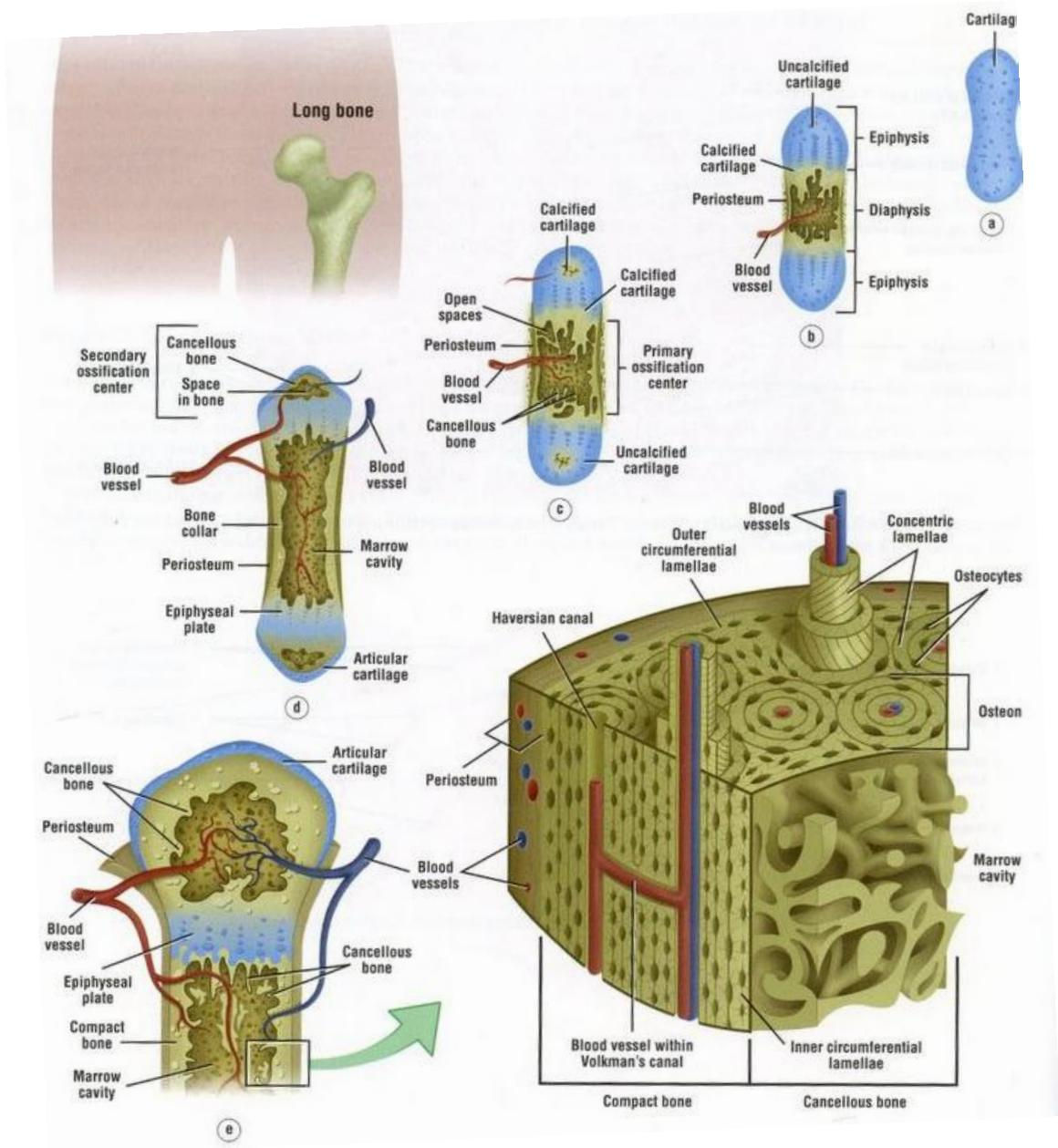

V. BONE



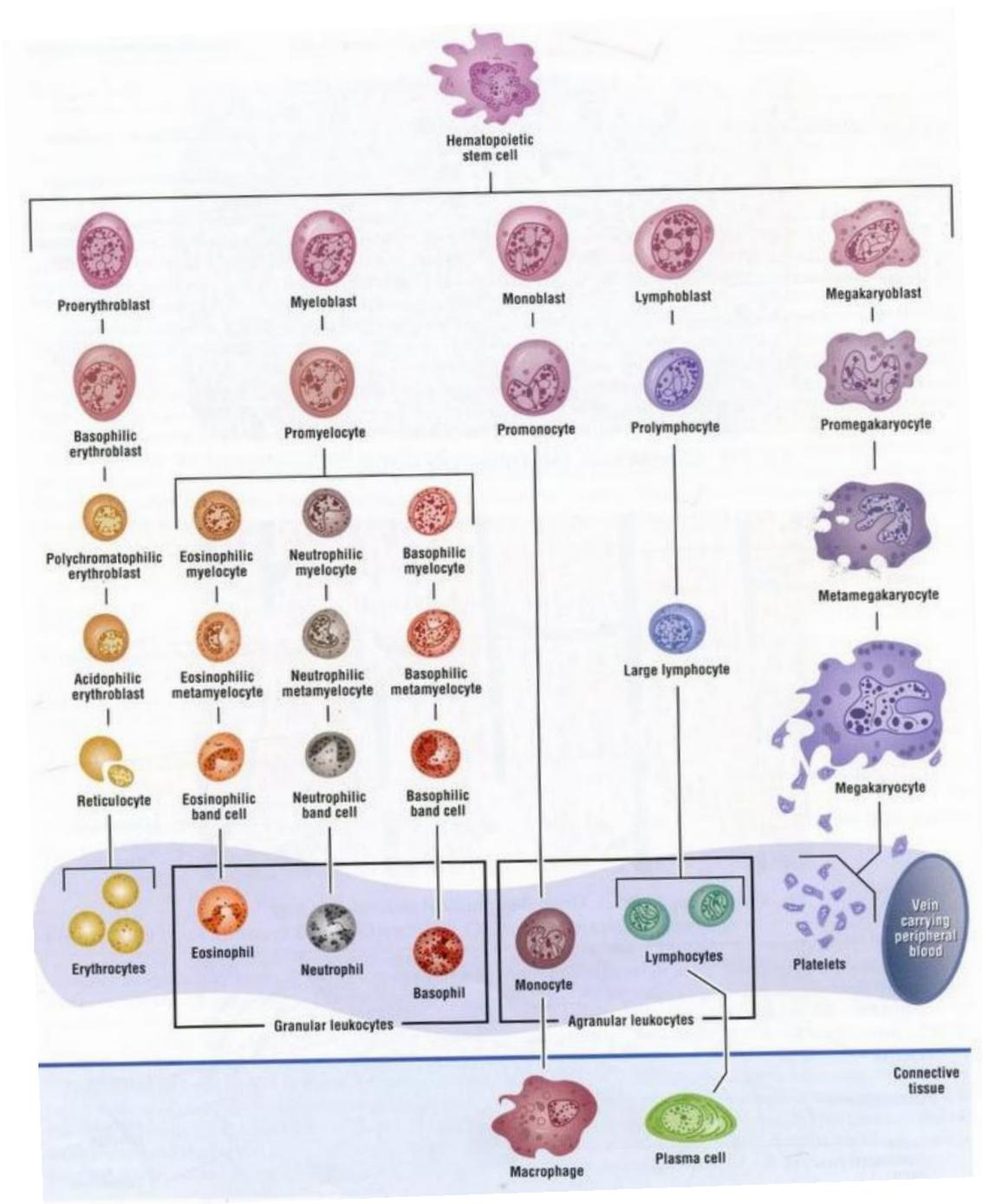

VI. BLOOD



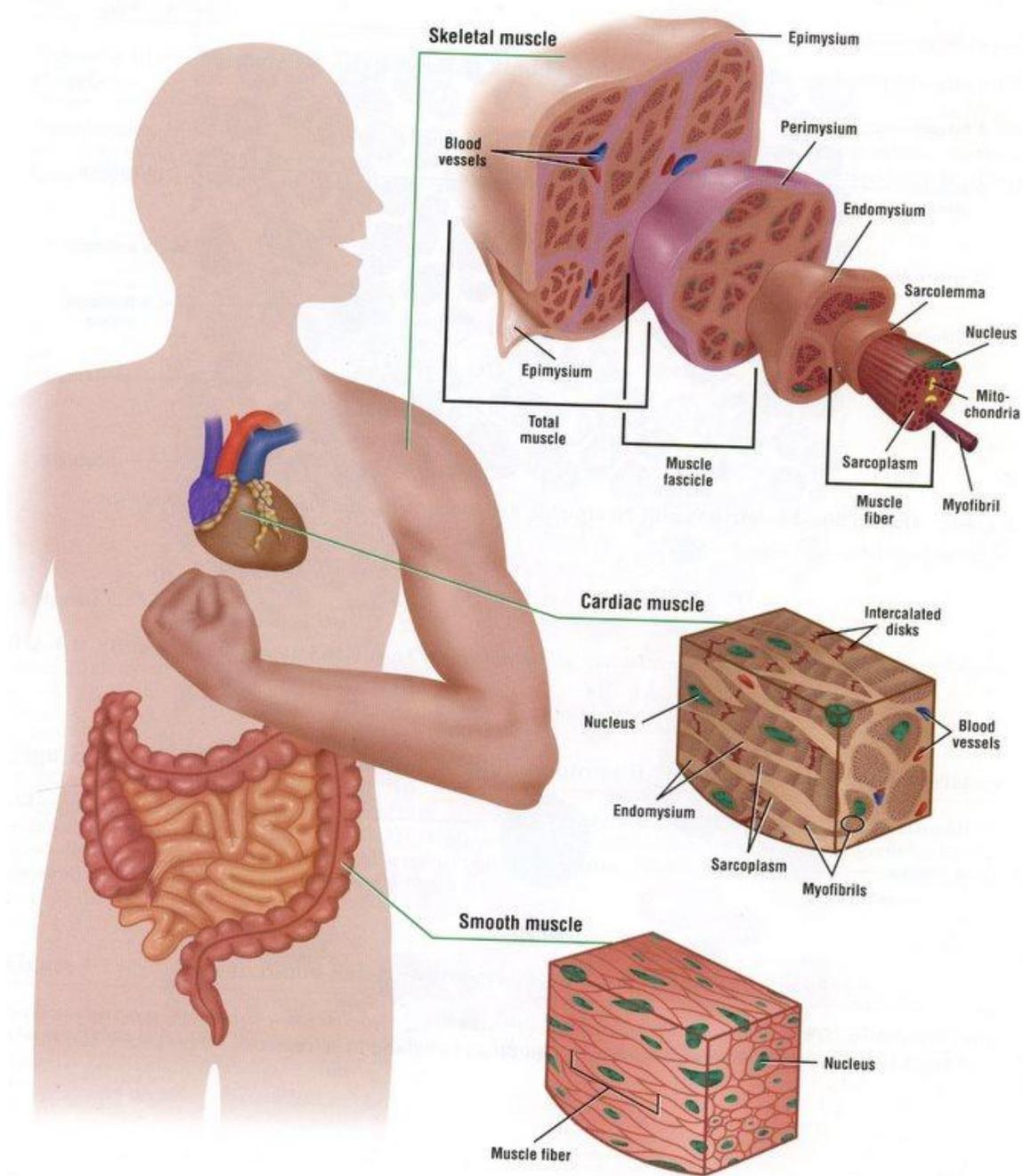

VII. MUSCLE TISSUE



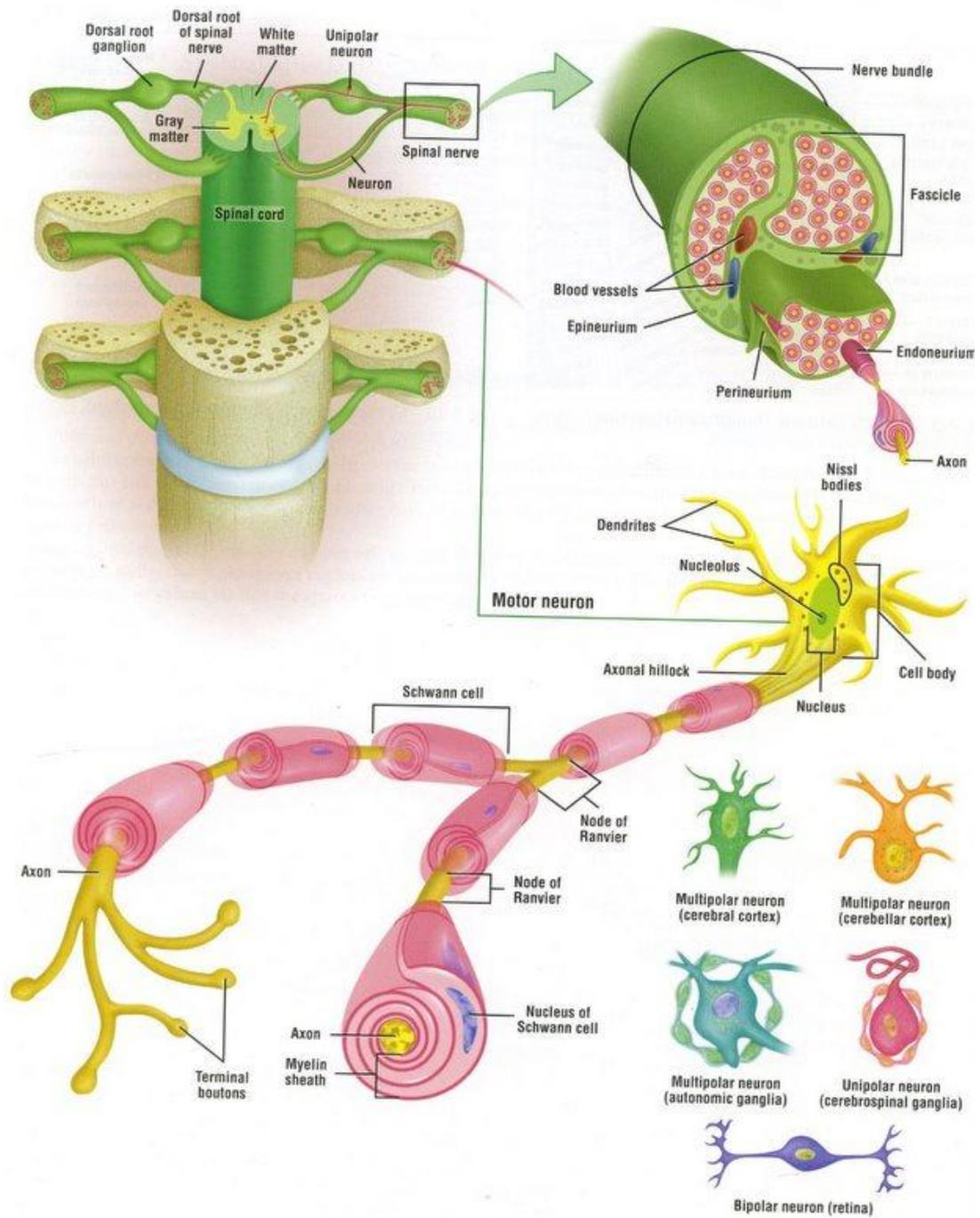

VIII. NERVOUS TISSUE



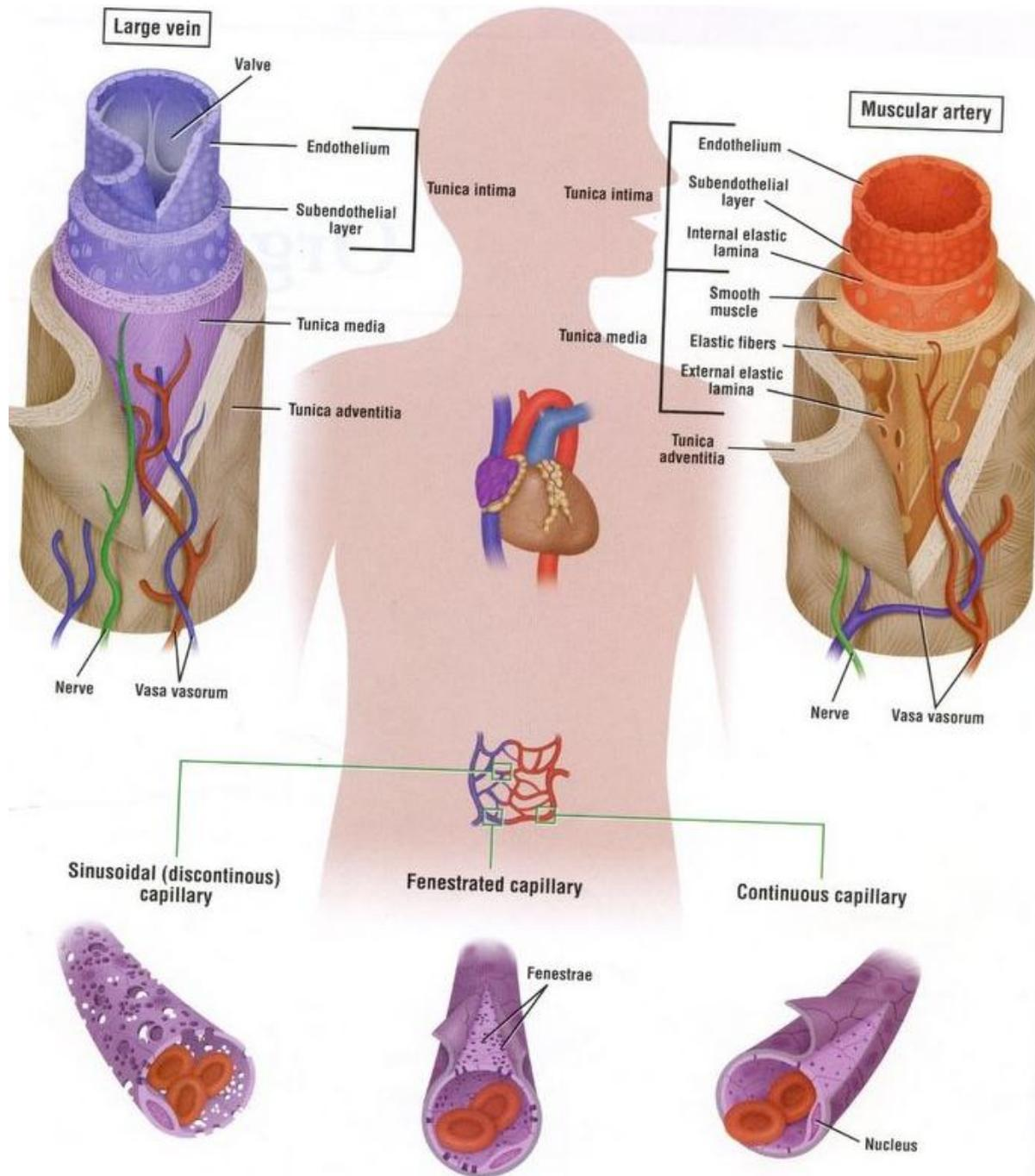

IX. CIRCULATORY SYSTEM



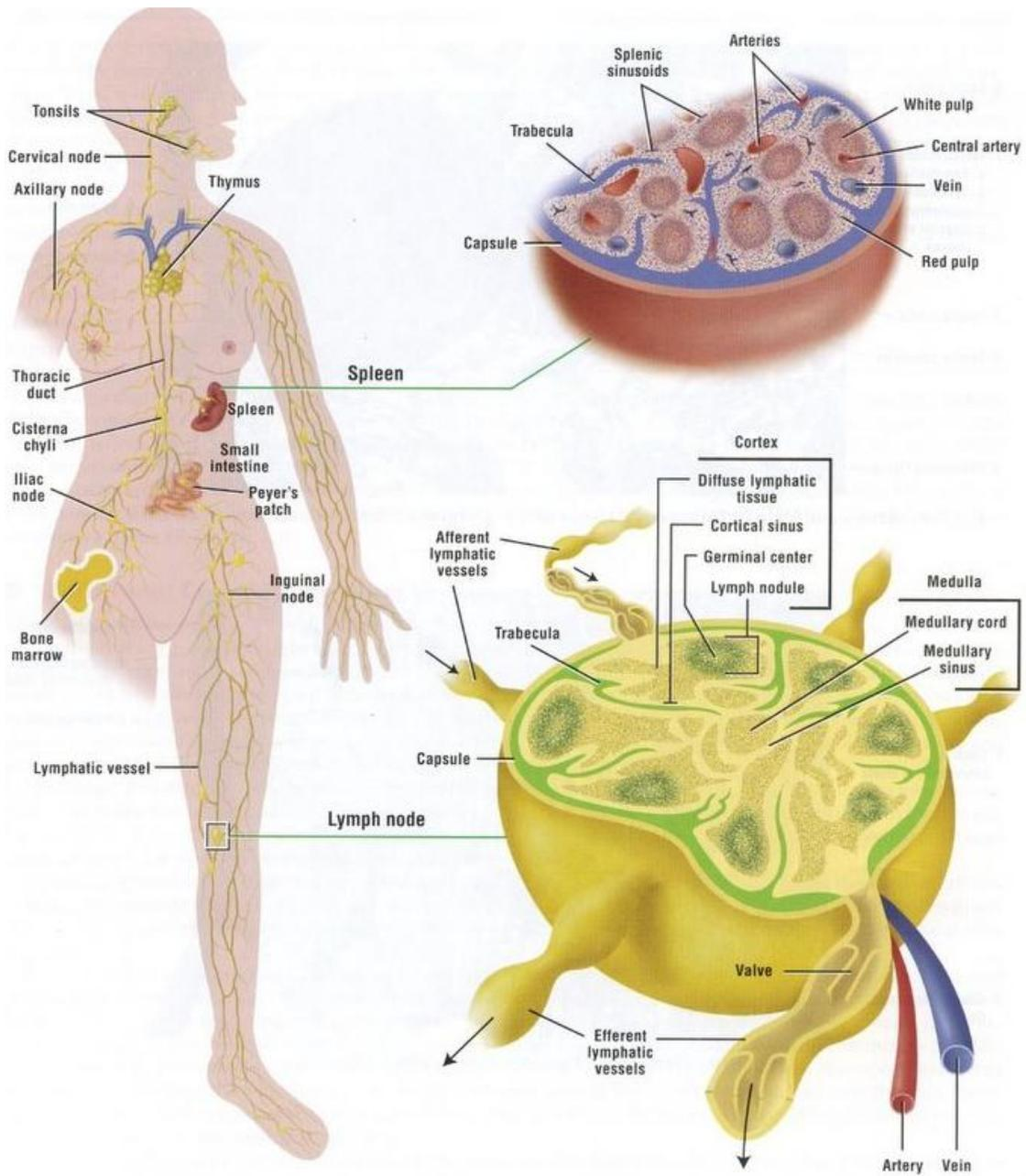

X. LYMPHOID SYSTEM



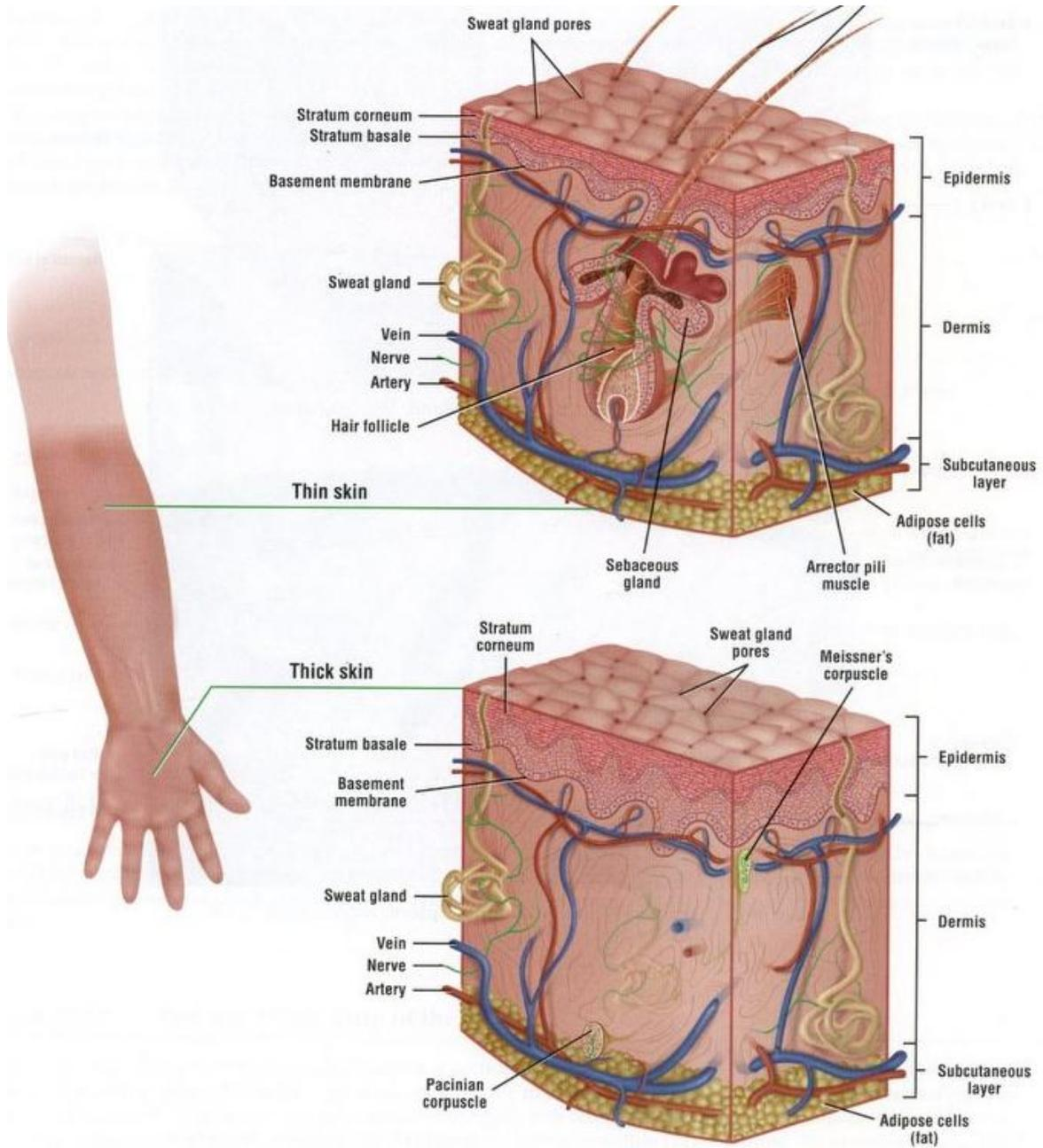

XI. INTEGUMENT



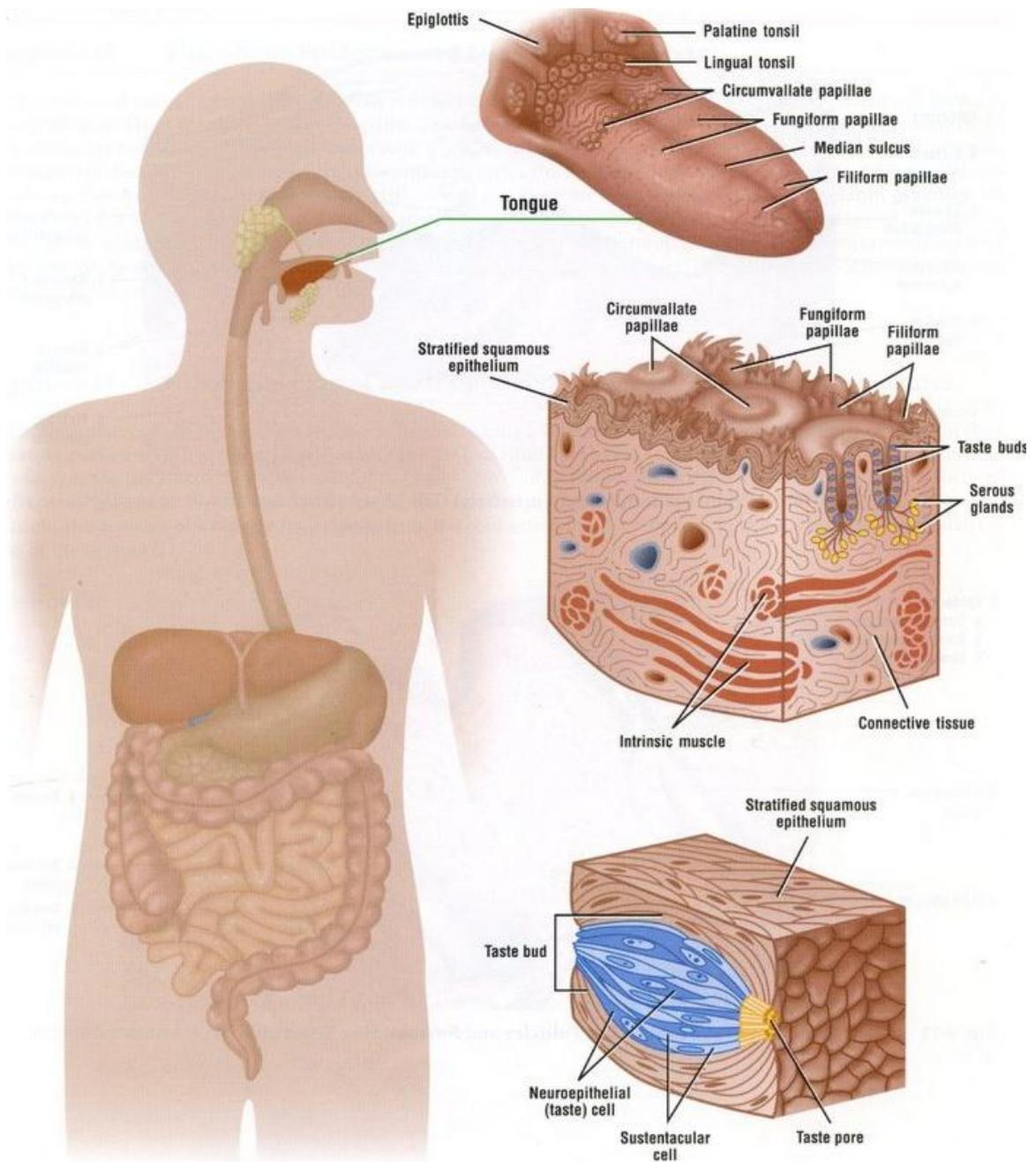

XII. DIGESTIVE SYSTEM



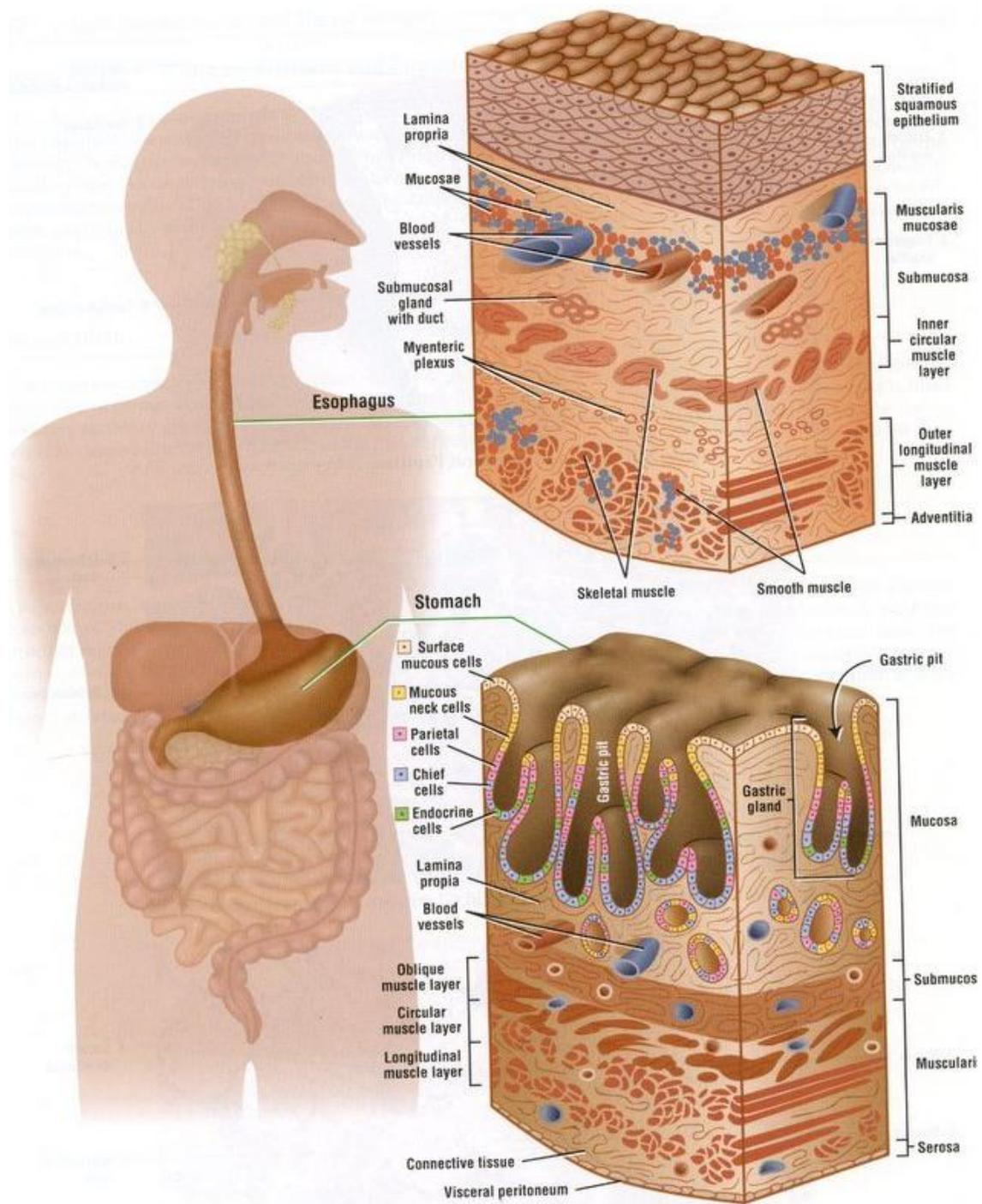

XIII. RESPIRATORY SYSTEM



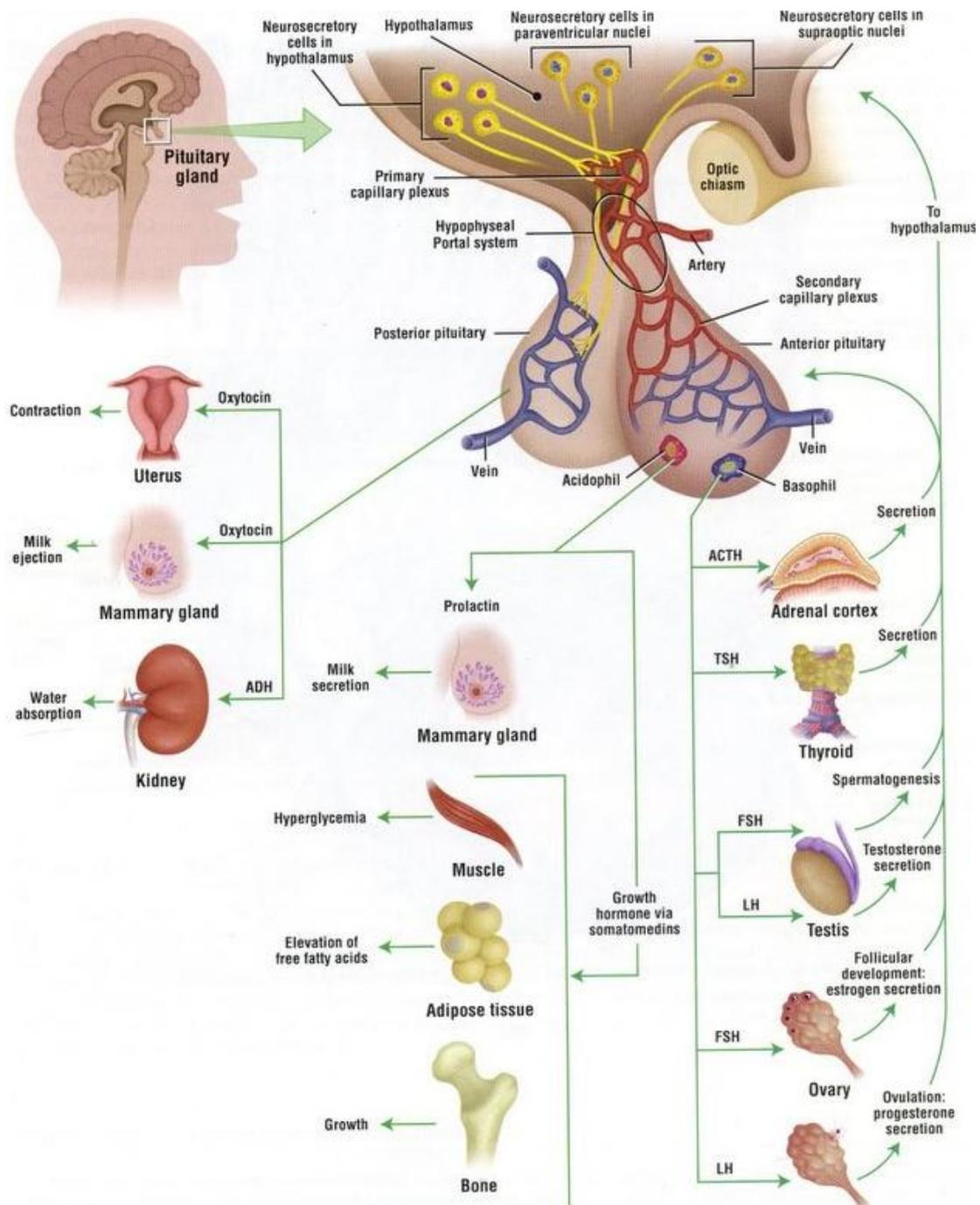

XIV.ENDOCRINAL SYSTEM



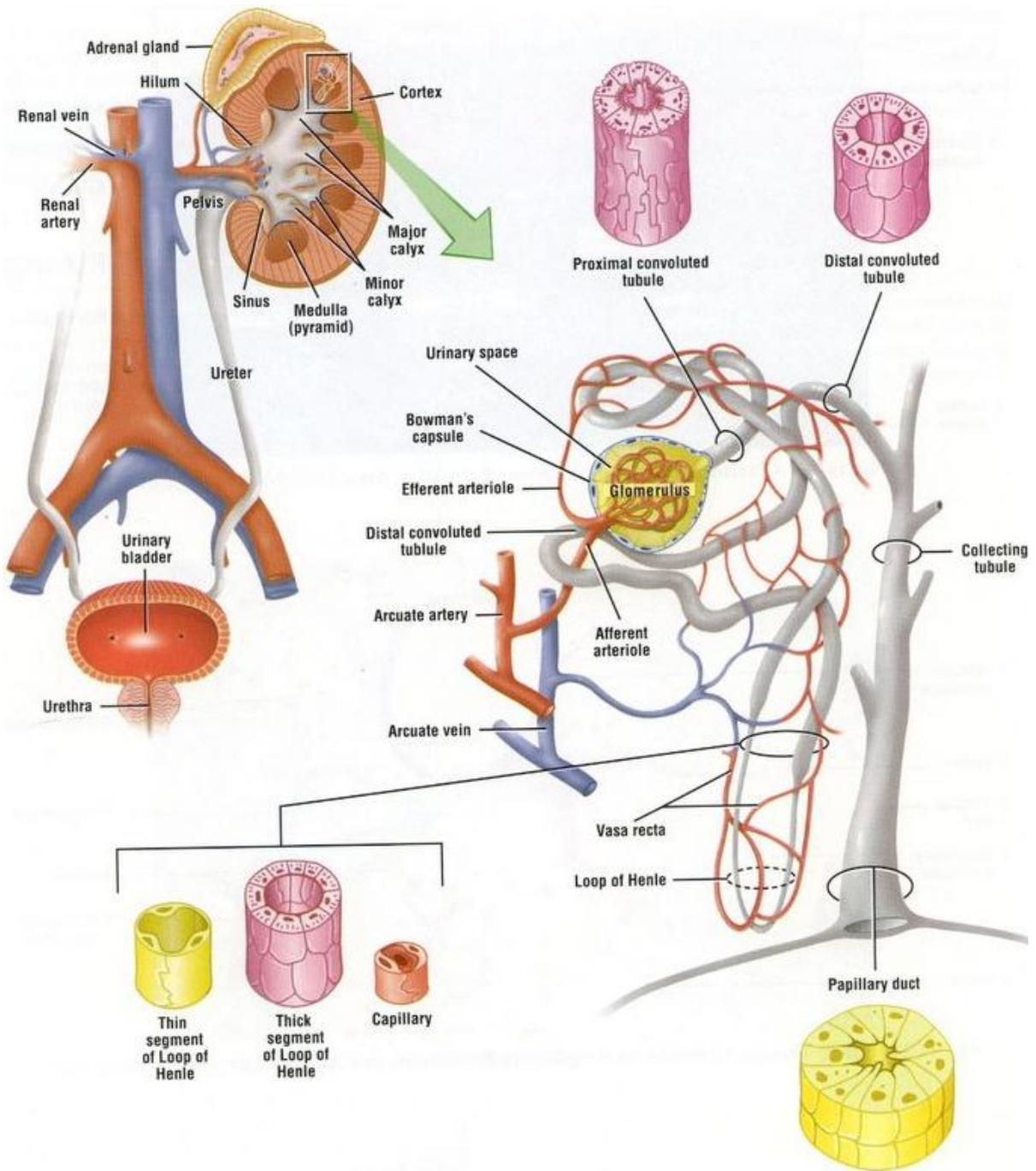

XV. URINARY SYSTEM